



ICAR

REC M 0022 E

International Commission for Alpine Rescue

Commission for Mountain Emergency Medicine

**Recommendation REC M 0022 of the Commission for Mountain Emergency
Medicine**

of 2007

about

VENOMOUS SNAKEBITE IN MOUNTAINOUS TERRAIN:

PREVENTION AND MANAGEMENT

(Running title – “Snakebite in the Mountains”)

VENOMOUS SNAKEBITE IN MOUNTAINOUS TERRAIN: PREVENTION AND MANAGEMENT

(Running title - “Snakebite in the Mountains”)

***OFFICIAL RECOMMENDATIONS OF THE INTERNATIONAL COMMISSION FOR MOUNTAIN
EMERGENCY MEDICINE AND OF THE MEDICAL COMMISSION OF THE INTERNATIONAL
MOUNTAINEERING AND CLIMBING FEDERATION (ICAR AND UIAA MEDCOMS)
INTENDED FOR MOUNTAINEERS, FIRST RESPONDERS, PARAMEDICS, NURSES AND
PHYSICIANS***

Jeff J. Boyd MBBS UIAGM^{1*}, Giancelso Agazzi MD², Dario Svajda MD³, Arthur J.
Morgan MBBCh⁴, Silvia Ferrandis MD⁵, Robert Norris MD⁶

¹ Emergency Physician, International Mountain Guide - Banff, Canada

² Vice President - Italian Alpine Club Medical Commission, Italy

³ Chief of Medical Commission - Mountain Rescue, Croatia

⁴ Medical Director - Mountain Club of South Africa National Rescue Committee, South
Africa

⁵ Emergency Service - Hospital Comarcal del Pallars, Spain

⁶ Stanford University Medical Center

*Corresponding author (Jeff J. Boyd) E-mail address: jbsnkbte@telus.net

Tel: 1(403)762-4974 Fax: 1(403)762-4193

This article reflects the consensus of opinion of the ICAR and UIAA MEDCOMS that have full responsibility for the content.

ABSTRACT

Objective. The prevention and management of venomous snakebite in the world's mountains present unique challenges. This paper presents a series of practical, clinically sound recommendations for management of venomous snakebite in a mountain environment.

Methods. The authors performed an extensive review of current literature using search engines and manual searches. They then fused the abundant knowledge of snakebite with the realities of remote first aid and mountain rescue to develop recommendations.

Results. A summary is provided of the world's most troublesome mountain snakes, and the mechanisms of toxicity from their bites. Preventive measures are described. Expected symptoms and signs are reviewed in lay and medical terms. A review of currently recommended first aid measures and advanced medical management for physicians, paramedics, and other clinicians is included.

Conclusions. Venomous snakebites in mountainous environments present unique challenges for management. This paper offers practical recommendations for managing such cases, and summarizes the approach to first aid and advanced management in two algorithms.

KEY WORDS

Snakebite, rescue, mountaineering, elapid, viper, antivenom, first aid

INTRODUCTION

Managing medical emergencies in mountainous terrain demands unique measures to deal with limited on-scene resources, communication and transportation difficulties, ongoing environmental stresses on victims, rescuers, equipment and supplies, and protecting the patient from hazards inherent in mountain rescue. Standard preparation and training are oriented towards the injuries resulting from mechanical trauma that constitute the majority of mountain emergencies¹. There is a need, however, for mountain travelers (“mountaineers”) and mountain rescuers to have a working knowledge of unusual emergencies such as snakebite both to prevent such injuries and to initiate appropriate management when necessary.

Venomous snakes are found in a number of mountain habitats (see Table 1), and bites occasionally occur in remote mountain settings. Management of such bites involves a wide spectrum of priorities. General prevention and management are comprehensively described in first aid manuals² and in emergency medicine textbooks^{3,4}. Such texts are rarely available on-scene during a mountain rescue, and communication links to obtain outside advice may not be available in remote areas or if communications fail⁵. For these reasons the Medical Commissions of the International Committee for Alpine Rescue and the International Mountaineering and Climbing Federation (the ICAR and UIAA MedComs) have compiled core knowledge and recommendations presented in this article.

METHODS

Reference articles were located by searching Pub Med, EMBASE, and Google Scholar using the phrase “snake bite” and similar terms. In addition, appropriate reference textbooks were hand searched. The search returned over 3,500 references that were then examined for relevance and current content. From these references, the recommendations found herein were developed.

EPIDEMIOLOGY

Venomous snakes inhabit the foothills and mountains of all the continents except Antarctica. Terrestrial snakes that are of most concern in the mountains are from the families Viperidae (vipers and pit vipers) and Elapidae⁶ (Table 1).

Globally, only approximately 15% of the 3,000 species of snakes are considered dangerous to human beings⁷. Of venomous snakebites reported in the United States (U.S.), it is estimated that significant envenomation occurs in only 80% of pit viper bites and 75% of coral snake bites^{8,9}. In other regions of the world, non-envenomations or “dry bites” also occur with regularity. The case fatality rate from pit viper bites in the U.S. has improved from 5-25% in the nineteenth century to 2.6% with the advent of critical care and to 0.28% with the introduction of antivenom³. Similarly, in South Africa and Europe the case fatality rate is currently reported as 0.3%¹⁰. However, in developing countries case fatality rates are reported to be considerably higher, with Nepal reporting a fatality rate of 27% in envenomed victims¹¹.

MECHANISMS OF TOXICITY AND SYMPTOMS AND SIGNS

It is important for those venturing into wilderness environments to learn the patterns of effects for the snake species found in their destinations. Snake venoms, particularly viperid venoms and necrotizing elapid venoms, contain many enzymes and other toxins (low molecular weight polypeptides) that disrupt cellular processes resulting in vascular damage and tissue destruction (e.g., muscle cell disruption - rhabdomyolysis). This results in tissue loss and release of potassium into the circulation. If potassium levels rise high enough (hyperkalemia) this may cause heart irregularities (dysrhythmias). Muscle destruction also releases protein (myoglobin) into the circulation and this can result in kidney damage (acute renal failure). Vascular damage allows leakage of fluid into the tissues resulting in peripheral edema, pulmonary edema, hypovolemia, and metabolic acidosis^{3,4}. Other toxins disrupt the coagulation process. Some promote coagulation and result in diffuse intravascular clotting which can, rarely, result in heart attacks (coronary artery thrombosis) or strokes^{12,13}. More commonly, snake venoms result in consumption of blood clotting factors and may produce incoagulable blood and excessive bleeding at essentially any site¹⁴ (e.g., bleeding in and around the brain - intracranial hemorrhage¹⁵).

Venom components, especially in many of the elapids, can also poison the nervous system causing numbness and muscle weakness, including weakness of the muscles of respiration leading to respiratory failure. Cardiac toxins can result in poor pumping of the heart (myocardial depression) as well as direct rhythm irregularities (e.g., atrial fibrillation, atrioventricular block, and ventricular tachycardia or fibrillation)^{16,17}.

Envenomation can cause early cardiovascular collapse (syncope, shock, cardiopulmonary arrest) notably in bites from European vipers (*Vipera* species)^{18,19}, Australian brown snakes (*Pseudonaja* species)²⁰, and some rattlesnakes^{21,22}. Early collapse may be due to fainting (neurogenic syncope), direct cardiac toxins, or severe allergic (anaphylactic or anaphylactoid) reactions^{18,20,22,23}.

In general, vipers tend to cause significant local effects (pain, swelling, bruising, and tissue necrosis) due to cellular and clotting toxins, though they may also cause systemic effects including bleeding, shock, and cessation of breathing in severe envenomations²⁴. A few viperid species, such as certain populations of the Mohave rattlesnake (*Crotalus scutulatus*), have neurotoxic components in their venoms that can cause significant neurological dysfunction in the absence of impressive local findings²⁵.

Many elapid venoms are predominantly neurotoxic and tend to cause less local effects. These snakes may cause paralysis (through either pre-synaptic or post-synaptic neurotoxins). Early findings following significant bites by these snakes tend to involve cranial nerve abnormalities (such as eyelid drooping [ptosis], difficulty speaking [dysarthria]) but may progress to disruption of breathing (respiratory failure). Some elapids, such as the Australian common tiger snake (*Notechis scutatus*) and eastern brown snake (*Pseudonaja textilis*), can cause clotting problems resulting in widespread bleeding¹⁴. Other elapids, such as Asian and African cobras, can cause significant local injury and severe necrosis^{26,27}. Spitting cobras and rinkhals can accurately spit venom

into the eyes of a victim from a distance of up to 2.5 meters. This causes severe conjunctival irritation and produces temporary or permanent impairment of the vision⁴. Systemic envenomation does not follow isolated ocular exposure to spitting cobra venom.

These generalities aside, every snakebite is different. There are countless variables involved in any particular incident including the species and health of the snake, the health of the victim, environmental conditions, and the care rendered. Thus, with a suspected venomous snakebite, the caregiver must be vigilant for the onset of a varied and complex sequence of outcomes – local changes, bleeding, neurological dysfunction, renal failure, cardiovascular collapse, and respiratory distress being among the most important. Some of the possible symptoms and signs of envenomation are listed in Table 2.

PREVENTION

Conscientious application of preventive measures during rescue and other operations can reduce the risk of snakebite even in areas with a high density of venomous snakes²⁸. Before going into a new area, gather as much information about the local snakes as possible including color photographs of indigenous species to be used for identification purposes. This will promote appropriate preventive behaviors, dictate what emergency equipment and supplies should be carried, and direct the most appropriate management should a bite occur. Clinicians traveling with expeditions to remote ranges should develop a snakebite management plan that considers limited logistics, methods

of evacuation, and access to antivenom resources. Preventive measures should include wearing adequate protective clothing such as long baggy trousers, long boots or gaiters, and thick socks when traveling in areas where venomous snakes may be encountered^{29,30}. Baggy (bloused) clothing provides some barrier protection and may reduce the depth of penetration if a bite occurs.

While walking, always scan the path ahead and look around carefully before squatting or sitting down. Probe ahead of you with a walking stick before entering an area with an obscured view of your feet. If preparing to step over a log, scan the other side before proceeding. Avoid putting hands into areas where snakes may be hiding such as in long grass, under rocks or logs, in trees, or on rock ledges. Gloves add a degree of protection. Be aware of snakes even in vertical places (e.g., on ledges or in fissures while climbing) or in the water (e.g., while canyoneering).

If a snake is seen, no attempt should be made to approach, capture or kill it. Many bites occur to victims attempting to move or kill a snake. If a snake has been killed, it should not be handled since recently killed snakes possess a reflex biting mechanism for some time after their death, and fatalities have occurred in victims bitten by decapitated snake heads³¹. In addition, venom remains active in dead snakes for long periods of time, and can result in envenomation if a person is penetrated by a fang while handling the specimen³².

Use a torch or flashlight at night when walking, and never go about with bare feet. Do not sleep in the open or in poorly sealed accommodation³³ in areas where snakes are common, and do not put sleeping bags near rocks, cave entrances or rubbish piles. Carefully check your sleeping bag, boots, and other equipment before use.

ON-SITE TREATMENT

Most recommendations for managing venomous snakebite are based on limited studies, and these recommendations should, therefore, be considered guidelines only. First aid and advanced medical treatment are summarized in Figures 1 and 2.

Snake Identification

Interviewing the victim and witnesses may reveal useful identification information³⁴. Digital photography of the snake using zoom settings may be helpful, but the snake should be approached only if it is safe to do so. A snake's effective striking range is approximately $\frac{1}{2}$ its body length. The remains of a killed snake, if needed for identification, are best maneuvered into a thick receptacle (e.g., heavy rucksack) with a stick or trekking pole. As all U.S. pit vipers are adequately covered by crotalid antivenoms available in this country, precise species identification of U.S. pit vipers is not necessary. It is important in other regions of the world to carefully identify the snake, as antivenoms in these regions may be species specific³⁵. Being able to differentiate a venomous snake from a nonvenomous snake is certainly worthwhile, as a bite by a harmless snake should not necessarily end an outing.

First aid

Safety, Basic Life Support (BLS), Victim Comfort, Secondary Survey: Initial

considerations for first aid should follow standard approaches and incorporate safety, Basic Life Support³⁶, comfort of the victim, and a targeted secondary survey.

Cardiopulmonary resuscitation (CPR) may be lifesaving and immediately necessary in snakebite producing early collapse^{18, 22}. Prolonged rescue breathing may be necessary³⁷.

Evaluate Bite, Remove Constrictions: The bite should be examined, and the leading edge of swelling marked indelibly with a line, along with the time of the observation in order to track progression. The circumference of the limb at a marked site above the wound can also be noted. If local effects progress, re-mark the perimeter with the time and measure the circumference every 30 minutes, or more frequently if advancing quickly. Rings, watches and constricting clothing should be removed to avoid a tourniquet effect as swelling progresses.

Do No Harm: Incision, excision, cryotherapy, heat, ice, poultices, topical chemicals or herbals, electrical shocks, alcohol, or stimulants offer no benefit and may worsen outcomes^{38,39}.

Mechanical Suction Not Recommended: Recent evidence indicates that mechanical suction devices do not extract venom, may impair natural oozing of venom from the bite and may increase tissue damage^{40,41,42,43}. Their use is, therefore, not recommended.

Dressings: The bite site should not be manipulated, though a simple, dry dressing can be applied.

Constriction Bands and Tourniquets: These have never been found to improve outcome, and due to their inherent risk of worsening local tissue damage should be avoided.

Pressure immobilization: Pressure immobilization (PI) is now recommended in many regions of the world for non-necrotizing elapid snakebites as it reduces absorption of these neurotoxic venoms into the central circulation^{44,45,46}. To apply pressure immobilization, a broad elastic or crepe bandage or a torn item of clothing is bound from the distal portion of the bitten limb firmly up over the bite site, at similar pressures as for a severely sprained ankle⁴⁷. The bandage is then wrapped up the extremity as far as possible and the limb is splinted or placed in a sling (Figure 3)⁴⁸. For PI to be effective, the pressures achieved by the wrap must be within a narrow range (approximately 40-70 mm Hg)⁴⁹. Pressures outside of this range are ineffective and may actually enhance venom spread⁵⁰. Use of a splint or sling is also required for the technique to work, and the victim must be carried from the location. Pressure immobilization should not be used if the offending snake's venom is of a necrotic variety, as with most vipers, pit vipers

and certain Asian and African cobras, due to the risk of worsening local venom effects^{26,27}. When used, PI should be left in place until the patient reaches definitive care and antivenom, if indicated, is started³⁹.

Splint: Whether or not PI is to be used, apply a splint to the limb to reduce pain, swelling and bleeding, and keep the victim at rest as much as possible.

Pain Control: Acetaminophen (paracetamol) will give pain relief, but avoid aspirin and anti-inflammatory agents (e.g., ibuprofen), which may worsen bleeding.

Fluid Management: If transport times are long and an intravenous line is not running, allow the victim to take clear liquids (but no solids) as long as there is no nausea or vomiting.

Logistics: The first responder should obtain expert advice and begin rescue logistics as early as possible by contacting the most appropriate local Emergency Dispatch Center, Emergency Department and/or Poison Center. The vast majority of rescues are initiated using modern wireless communications¹ and mountaineers are encouraged to carry wireless devices appropriate to the region. Mobile cell-phones that use CDMA (Code Division Multiple Access) technology have greater ranges (up to 70 km) than GSM (Global System for Mobile) phones (limited to 35 km), and analogue modes give greater range than these CDMA and GSM digital modes. Hand-held programmable radios may be useful in areas with repeater networks that allow emergency access. Satellite

phones are the only option in many remote mountain ranges. Intervening obstacles such as mountains or canyon walls impair all wireless communications and may render them useless.

Helicopter rescue has become common⁵¹ though this may require a ground team to first get the victim to a suitable location for slinging or hoisting. Attempting to sling or hoist through trees is hazardous⁵. Helicopter operations are limited by availability, fuel capacity, geography, weather, and visibility.

Rescue team requirements will be influenced by factors such as the need for ground evacuation, and first aid and medical management on scene and during transport.

Rescue breathing may be required for many hours or even days when evacuation is delayed especially after serious neurotoxic elapid envenomation³⁷.

Eye Exposure to Spitting Cobra Venom: Irrigate the eyes extensively with water or saline for 15–20 minutes^{52,53}.

Transport: Transport should not be significantly delayed by any first aid measure.

Advanced medical treatment

This section is intended for qualified clinicians, and presumes that all appropriate measures in “***First Aid***” have been instituted.

Baseline physical examination: The physical examination should be targeted and brief with special attention to the bite area as well as the cardiovascular, pulmonary, and neurological systems to obtain a baseline assessment.

Monitoring: Monitor vital signs, key physical findings (e.g., soft tissue swelling and evidence of neurotoxicity), and cardiac rhythm and oximetry when available.

Intravenous (IV) access: Ideally, at least two, large-bore IV lines should be started to provide access for fluid and antivenom administration as needed. In a mountain wilderness setting, it is not unusual for victims to be somewhat volume depleted from physical activity and reduced fluid intake. This can compound venom-induced hypotension. It is, therefore, prudent to provide hydration to the victim prior to or during transport as long as there is no contraindication to doing so. If hypotension occurs, the victim should receive IV physiologic crystalloid resuscitation (20 ml per kg, repeated as necessary). Intraosseous (IO) access is an alternative if the victim is in shock and an IV line cannot be established. Fluids administered through an IO line may need to be given under pressure. A blood pressure cuff can be wrapped around the fluid bag and inflated to a pressure that achieves an adequate flow rate.

Oxygen: Oxygen should be administered according to the clinical condition and availability.

Analgesia: Local pain may be severe, especially after most viperid and some elapid bites, and may require parenteral opiates. Alternatively, ketamine has been advocated for analgesia in wilderness settings⁵⁴ and for mountain rescue⁵⁵ though its use has not been studied in snakebite.

Advanced Life Support (ALS) interventions: Early collapse following a snakebite (within minutes) could be due to venom toxicity or an anaphylactic or anaphylactoid reaction. Such patients should be managed with IV fluid boluses, intramuscular (IM) epinephrine (0.01 ml/kg of 1:1000 solution up to 0.5 ml), antihistamines, and steroids⁵⁶ in addition to antivenom as soon as possible¹⁸ (see later). Intramuscular injections should be avoided in a coagulopathic patient if possible, but, if necessary, concentrated direct pressure should be applied to the site to prevent hematoma formation. Alternatively, if cardiovascular collapse is severe, epinephrine may be administered cautiously IV according to ALS guidelines for anaphylaxis⁵⁶. Likewise, cardiac dysrhythmias should be managed according to ALS guidelines⁵⁷.

Airway intervention: If the patient develops respiratory distress, ventilations may need to be supported using a bag-valve-mask, mouth-to-mask, or mouth-to-mouth technique. Definitive control of the airway is obtained via placement of a cuffed endotracheal tube below the vocal cords, generally via direct laryngoscopy, but this should be done with great care to avoid traumatizing the airway and causing additional bleeding and swelling. The use of sedating and paralytic agents (rapid sequence intubation) may be needed. If, however, it is predicted that securing the airway will be difficult, it may be

best to perform intubation under direct visualization with the patient lightly sedated, but not paralyzed (i.e., awake intubation). In the wilderness setting, if airway equipment is very limited, the availability of an endotracheal tube and stylet may allow securing the airway of an apneic victim by the digital or tactile technique. As a last resort, if the need for a secured airway exists and the patient cannot be intubated from above the cords, a surgical airway (cricothyrotomy) is needed, though this can be especially challenging if the victim is coagulopathic. In bites to the head or neck, as might occur in a person climbing up a rock face, airway management should be considered early, before severe edema and coagulopathy develop.

Antivenoms: All currently available snake antivenoms are heterologous serums produced by injecting laboratory animals (generally horses or sheep) with the venoms of snakes for which the product is intended. Antivenoms are relatively specific for the venoms for which they are protective, and there is little to no cross protection against venoms of unrelated snakes. All heterologous serums carry a risk of inducing acute adverse reactions, typically anaphylactic or anaphylactoid in nature, or delayed serum sickness.

Field Administration of Antivenom: The decision as to whether or not to carry antivenom on wilderness excursions must be made based on several factors. These include the risk of snakebite (based on snake population densities and the practicality of preventive measures), the logistics related to evacuation (transportation availability, access to definitive care, etc.), the availability of equipment and expertise to administer antivenom

and deal with potential complications, and the financial resources of the team. In well equipped and adequately staffed expeditions to remote regions, having antivenom immediately available might prove beneficial, as the sooner antivenom is given after a significant bite, the more effective it will be⁵⁸. In elapid envenomations, for example, neurotoxicity, once established, may not be reversible with antivenom and the consequences, including respiratory failure, may persist for weeks. Administering antivenom in such bites at the earliest sign of toxicity may prevent the need for prolonged intubation and mechanical ventilation⁵. While the ability of antivenom to prevent local tissue damage following necrotizing bites is suspect, any benefit of the antiserum in this regard is clearly dependent on getting it on board within the first hour following the bite⁵⁸ - a requirement that can only be met if antivenom is available in the field.

Likewise, a qualified rescue team may consider carrying antivenom to a snakebite victim in the field in circumstances where rescue may be prolonged, if the bite appears severe, and if snake identification allows the appropriate choice of antivenom⁵. Field transport of antivenom must always ensure appropriate storage conditions as detailed in the manufacturer's product insert.

Depending on the quality of the product used, acute anaphylactic or anaphylactoid reactions may develop in 5 – 80% of patients given antivenom³⁸. Field antivenom therapy should, therefore, only be contemplated when a qualified clinician is on scene and when all equipment and drugs are available to manage an anaphylactic or

anaphylactoid reaction (i.e., definitive airway drugs and equipment, IV supplies, epinephrine, antihistamines, and corticosteroids)³.

Antivenom administration should generally proceed according to the manufacturer's product insert, which may need to be translated into the physician's native language before embarking on an expedition or rescue. The insert provides information regarding the species covered by the product and dosage recommendations. It may be prudent, whenever possible, to confirm recommended dosing and re-dosing intervals with a physician knowledgeable with use of the chosen antiserum as antivenom product inserts produced by some manufacturers may contain misleading or erroneous recommendations⁵⁹. Antivenom should only be given intravenously (or IO). The total dose to be given should be placed into an IV bag and the infusion should be started slowly for the first several minutes. If no reaction occurs, the rate is increased to get the total dose in within 1 to 2 hours.

Skin pre-testing for potential allergy to antivenom, though occasionally recommended by manufacturers, is unreliable and delays antivenom administration, and should be omitted^{3,4}.

It is possible that acute anaphylactic or anaphylactoid reactions to antivenom may be prevented or blunted by expanding the victim's intravascular volume with crystalloid, and by pretreating with standard doses of IV antihistamines (H₁ and H₂ blockers) and, when the risk of reaction is felt to be particularly high, subcutaneous epinephrine⁶⁰. The

efficacy of prophylactic antihistamines is controversial⁶¹. Caution must be used if pre-treating with epinephrine in a patient with coagulopathy, as epinephrine-induced hypertension could increase the risk of intracranial hemorrhage^{62,63}. Whether or not pretreatment is used, these drugs must be immediately available to intervene if an acute reaction occurs^{3,56}.

Anticholinesterase Trial for Venom-Induced Neurotoxicity: The anticholinesterase drugs, edrophonium and neostigmine, may reverse the effects of snake venoms with post-synaptic neurotoxins, such as some cobras (e.g., *Naja* sp.) and Australian death adders (*Acanthopis* sp.)^{64,65,66}. It is reasonable to administer a test dose of an anticholinesterase drug in any victim of snakebite who is demonstrating clear neurological dysfunction (e.g., ptosis). Patients should be pretreated with atropine (adults: 0.5 mg IV; children: 0.02 mg/kg body weight; minimum 0.1 mg). After this, edrophonium (0.25 mg/kg IV; maximum 10 mg) or neostigmine (0.025-0.08 mg/kg IV; maximum 2.5 mg) is given. If after 5 minutes there is clear improvement in neurological function, the patient should receive additional neostigmine at a dose of 0.01 mg/kg, up to 0.5 mg IV every 30 minutes as needed until recovery occurs⁶⁴. Atropine should also be re-dosed periodically as indicated by significant bradycardia especially with hypotension. Anticholinesterase therapy may reverse neurotoxicity to a degree such that intubation and ventilatory support are not required, making extraction from the mountain much easier. Care must be taken to closely monitor the victim, however, during such therapy and evacuation, for any evidence of cholinergic crisis, to ensure that neurotoxicity is not progressing, and to prevent aspiration.

Disposition

Any victim clearly bitten by a venomous snake should be immediately evacuated from the field to definitive medical care, regardless of whether or not there are early findings of envenomation. Once definitive care is reached, all victims with clear evidence of venom toxicity must be admitted for at least 24 hours, even if antivenom is not required. In the U.S., victims who are asymptomatic for 6 to 8 hours following a pit viper bite can be discharged home with instructions to return if they develop any delayed signs or symptoms. In other regions of the world, even asymptomatic patients should be admitted to hospital for 24 hours of observation given the potential delay in onset of venom toxicity²².

Limitations

This article is intended to provide mountaineers, first responders and rescue clinicians with a working knowledge of snakebite in the mountains. Readers are encouraged to seek more extensive information regarding the indigenous snakes of the regions they will be visiting or in which they provide rescue support, and to develop specific management and evacuation plans before they leave on their next trip into the mountains.

Disclosure

None of the authors have any commercial affiliations that might pose a conflict of interest.

ACKNOWLEDGEMENTS

These recommendations have been discussed and officially approved at the ICAR MEDCOM meetings in Liechtenstein, April 15-17, 2004, in Zakopane, Poland October 13-17, 2004 and in Paklenica, Croatia April 12-16, 2004 by the following members of the International Commission for Mountain Emergency Medicine: Hermann Brugger (President) (I), Giancelso Agazzi (I), Borislav Aleraj (HR), Jan Beaufort (CZ), Jeff Boyd (CA), Ramon Chiocconi (Corresponding member) (Argentina), Tore Dahlberg (N), Florian Demetz (I), Fidel Elsensohn (Vice President) (A), John Ellerton (GB), Silvia Ferrandis (UIAA MedCom) (E), Herbert Forster (D), Hans Jacomet (CH), Sylveriusz Kosinsky (PL), Horia Lapusan (RO), Xavier Ledoux (F), Peter Mair (A), Peter Paal (I), Peter Rheinberger (FL), Günther Sumann (A), Dario Svajda (HR), Michael Swangard (CA), David Syme (GB), Iztok Tomazin (SLO), Urs Wiget (CH), Eveline Winterberger (CH), Gregoire Zen Ruffinen (CH), Igor Zuljan (HR). Both Silvia Ferrandis and Arthur Morgan have represented the UIAA MedCom during these meetings and communications and have obtained the assent of the President of the UIAA MedCom, Buddha Basnyat, for the "Prevention" section.

Gratitude is additionally expressed to Dr Michael Shuster and Ms Kiera Traversy for assistance with this paper.

References

1. Johnson L. An introduction to mountain search and rescue. *Emerg Med Clin N Am* 2004; 22:511–524.
2. Wilkerson J, ed. *Medicine for Mountaineering*. 5th ed. Seattle, WA: The Mountaineers Books; 2001.
3. Norris RL, Bush SP. North American venomous reptile bites. In: Auerbach PS, ed. *Wilderness Medicine*. 4th ed. New York, NY: Elsevier; 2001:896 –926.
4. Norris RL, Minton SA. Non-North American venomous reptile bites. In: Auerbach PS, ed. *Wilderness Medicine*. 4th ed. New York, NY: Elsevier; 2001:927-951.
5. Nocera A, Gallagher J, White J. Severe tiger snake envenomation in a wilderness environment. *Med J Aust* 1998; 168: 69-71.
6. Chippaux JP. Snake-bites: appraisal of the global situation. *Bull WHO* 1998;76:515-524.
7. Russell FE. When a snake strikes. *Emerg Med* 1990;22(12):20-43.
8. Gold BS, Barish RA, Dart RC. North American snake envenomation: diagnosis, treatment and management. *Emerg Med Clin N Am* 2004;22(2):423-443, ix.
9. Kitchens CS, Van Mierop LHS. Envenomation by the eastern coral snake: a study of 39 victims. *JAMA* 1987;258(12):1615-1618.

10. Blaylock R. Epidemiology of snakebite in Eshowe, KwaZulu-Natal, South Africa. *Toxicon* 2004;43(2):159-166.
11. Sharma SK, Chappuis F, Jha N, Bovier PA, Loutan L, Koirala S. Impact of snake bites and determinants of fatal outcomes in southeastern Nepal. *Am J Trop Med Hyg* 2004;71(2):234-238.
12. Johnston MA, Fatovich DM, Haig AD, Daly FF. Successful resuscitation after cardiac arrest following massive brown snake envenomation. *Med J Aust* 2002;177(11-12):646-649.
13. Maheshwari M, Mittal SR. Acute myocardial infarction complicating snake bite. *J Assoc Physicians India* 2004;52:63-64.
14. White J. Snake venoms and coagulopathy. *Toxicon* 2005;45(8):951-967.
15. Bartholdi D, Selic C, Meier J, Jung HH. Viper snakebite causing symptomatic intracerebral hemorrhage. *J Neurol* 2004;251(7):889-891.
16. Hafeez S, Majeed I. Cardiac dysrhythmia as a presentation of snakebite. *J Coll Physicians Surg Pak* 2004;14(1):48-49.
17. Thewjitcharoen Y, Poopitaya S. Ventricular tachycardia, a rare manifestation of Russell's viper bite: case report. *J Med Assoc Thai* 2005;88(12):1931-1933.
18. Warrell D. Treatment of bites by adders and exotic venomous snakes. *BMJ* 2005;331:1244-1247.

19. Petite J. Viper bites: treat or ignore? Review of a series of 99 patients bitten by *Vipera aspis* in an alpine Swiss area. *Swiss Med Wkly* 2005;35:618-625.
20. Currie B. Snakebite in Tropical Australia, Papua New Guinea and Irian Jaya. *Emergency Medicine* 2000;12:285–294.
21. Brooks DE, Graeme KA. Airway compromise after first rattlesnake envenomation. *Wilderness Environ Med* 2004;15(3):188-193.
22. Norris RL, Wilkerson JA, Feldman J. Rattlesnakes can cause sudden death: syncope, massive aspiration, and death following snakebite. *Wilderness Environ Med* 2007;17(1): In press.
23. Currie, BJ. Treatment of snakebite in Australia: The current evidence base and questions requiring collaborative multicentre prospective studies. *Toxicon* 2006. In print.
24. Bush SP. Snake Envenomations, Rattle. eMedicine Specialties>Emergency Medicine>Environmental. Available at: <http://www.emedicine.com/emerg/topic540.htm>. Accessed January 27, 2007.
25. Farstad D, Thomas T, Chow T, Bush S, Stiegler P. Mojave rattlesnake envenomation in southern California: a review of suspected cases. *Wilderness Environ Med* 1997;8(2):89-93.
26. Warrell, D. Clinical toxicology of snakebite in Asia. In: Meier J, White J, eds. *Handbook of Clinical Toxicology of Animal Venoms and Poisons*. Boca Raton, FLA: CRC Press; 1995:493-595.

27. Warrell, D. Clinical toxicology of snakebite in Africa and the Middle East. In: Meier J, White J, eds. *Handbook of Clinical Toxicology of Animal Venoms and Poisons*. Boca Raton, FL: CRC Press; 1995:433-492.
28. Iserson KV. Incidence of snakebite in wilderness rescue. *JAMA* 1988; 260:1405.
29. Junghanss T, Bodio M. [Poisonous snake bites: prevention--first aid--clinical management]. *Ther Umsch*.2001;58(6):394-398.
30. Rose JW. Treatment for snakebite in US Naval Units deployed ashore and the use of antivenin. *AFPMB Bulletin* [electronic journal]. Available at: <http://www.afpmb.org/bulletin/vol25/Snakebite%2025%20August%202004.pdf>. Accessed January 27, 2007.
31. Carroll RR, Hall EL, Kitchens CS. Canebrake rattlesnake envenomation. *Ann Emerg Med* 1997;30:45-48.
32. Griffen D, Donovan JW. Significant envenomation from a preserved rattlesnake head (in a patient with a history of immediate hypersensitivity to antivenin). *Ann Emerg Med* 1986;15(8):955-958.
33. Bawaskar HS, Bawaskar PH. Envenoming by the common krait (*Bungarus caeruleus*) and Asian cobra (*Naja naja*): clinical manifestations and their management in a rural setting. *Wilderness Environ Med* 2004;15(4): 257-266.

34. Corbett SW, Anderson B, Nelson B, Bush S, Hayes WK, Cardwell MD. Most lay people can correctly identify indigenous venomous snakes. *Am J Emerg Med* 2005;23(6):759-762.
35. Cheng AC, Currie BJ. Venomous snakebites worldwide with a focus on the Australia-Pacific region: current management and controversies. *J Intensive Care Med* 2004;19(5):259-269.
36. Guidelines 2005 for Cardiopulmonary Resuscitation and Emergency Cardiovascular Care. *Circulation Suppl* 2005;IV:18-34.
37. Moffett MW. In memory of Joseph Slowinski. Available at: http://www.doctorbugs.com/Joseph_Slowinski.html. Accessed January 27, 2007.
38. Theakston RD, Warrel DA, Griffiths E. Report of a WHO workshop on the standardization and control of antivenoms. *Toxicon* 2003;41(5):541-557.
39. McKinney PE. Out-of-hospital and interhospital management of crotaline snakebite. *Ann Emerg Med* 2001;37(2):168-174.
40. Bush SP. Snake suction devices don't remove venom: they just suck. *Ann Emerg Med* 2004;43(2):187-188.
41. Alberts MB, Shalit M, LoGalbo F. Suction for venomous snakebite: a study of "mock venom" extraction in a human model. *Ann Emerg Med* 2004;43:181-186.
42. Bush SP, Hegewald KG, Green SM, Cardwell MD, Hayes WK. Effects of a negative pressure venom extraction device (Extractor) on local tissue injury after

artificial rattlesnake envenomation in a porcine model. *Wilderness Environ Med* 2000;11(3):180-188.

43. Guidelines 2005 for Cardiopulmonary Resuscitation and Emergency Cardiovascular Care. *Circulation Suppl* 2005;IV:199.

44. Sutherland SK, Coulter AR, Harris RD. Rationalisation of first-aid measures for elapid snakebite. *Lancet* 1979; 1: 183-185.

45. Winkel KD, Hawdon GM, Levick N. Pressure immobilization for neurotoxic snake bites. *Ann Emerg Med* 1999;34(2):294-295.

46. Norris RL. Snake Envenomations, Coral. eMedicine Specialties>Emergency Medicine>Environmental. Available at: <http://www.emedicine.com/emerg/topic542.htm>. Accessed January 27, 2007.

47. Edmondson KW. Treatment of snakebite. *Med J Aust* 1979;2:257.

48. Davidson TM. Sam splint for wrap and immobilization of snakebite. *Wilderness Environ Med* 2001;12(3):206-207.

49. Norris RL, Ngo J, Nolan K, Hooker G. Physicians and lay people are unable to apply pressure immobilization properly in a simulated snakebite scenario. *Wilderness Environ Med* 2005;16(1):16-21.

50. Howarth DM, Southee AE, Whyte M. Lymphatic flow rates and first-aid in simulated peripheral snake or spider envenomation. *Med J Aust* 1994;161(5):695-700.

51. Tomazin I, Kovacs T; ICAR MedCom. Medical considerations in the use of helicopters in mountain rescue. *High Alt Med Biol* 2003;4(4):479-483.
52. Schrire L, Muller GJ, Pantanowitz L. *The Diagnosis and Treatment of Envenomation in South Africa*. South African Institute for Medical Research; 1996.
53. Standard Treatment Guidelines and Essential Drugs List for South Africa Primary Health Care 2003 Edition. Available at: <http://www.doh.gov.za/docs/factsheets/pharma/primary/2003/edlphc301-350.pdf> . Accessed January 27, 2007.
54. Wedmore IS, Johnson T, Czarnik J, Hendrix S. Pain management in the wilderness and operational setting. *Emerg Med Clin North Am* 2005;23(2):585-601.
55. Thomas A, Wiget U, Rammlmair G. Treatment of Pain on the Field. ICAR MedCom Recommendation M 0010. Available at: <http://www.ikar-cisa.org/ikar/images/RECM0010E.pdf>. Accessed January 27, 2007.
56. Guidelines 2005 for Cardiopulmonary Resuscitation and Emergency Cardiovascular Care. *Circulation* Suppl 2005;IV-143-145.
57. Guidelines 2005 for Cardiopulmonary Resuscitation and Emergency Cardiovascular Care. *Circulation* Suppl 2005;IV:57-88.
58. Norris RL, Thompson RC, Dery R et al. Regional versus systemic antivenom administration in the treatment of snake venom poisoning in a rabbit model: a pilot study. *Wild Environ Med* 2003;14(4):231-235.

59. Simpson ID, Norris RL: Snake antivenom product guidelines in India: "The devil is in the detail." *Wild Environ Med*; In press.
60. Premawardhena AP, de Silva CE, Fonseka MM, et al. Low dose adrenaline to prevent acute adverse reactions to antivenom serum in people bitten by snakes: randomised, placebo controlled trial. *BMJ* 1999; 318: 1041-1043.
61. Cheng AC, Winkel KD. Antivenom efficacy, safety and availability: measuring smoke. *Med J Aust* 2004;180(1):5-6.
62. Guwarammana IB et al. Parallel infusion of hydrocortisone +/- chlorpheniramine bolus injection to prevent acute adverse reactions to antivenin for snakebites. *Med J Aust* 2004;180(1):20-23.
63. Dassanayake AS, Karunanayake P, Kasturiratne KT, et al. Safety of subcutaneous adrenaline as prophylaxis against acute adverse reactions to anti-venom serum in snakebite. *Ceylon Med J* 2002;47:48-49.
64. Little M, Pereira P. Successful treatment of presumed death-adder toxicity using anticholinesterases. *Emergency Medicine* 2000;12:241-245.
65. Gold BS. Neostigmine for the treatment of neurotoxicity following envenomation by the Asiatic Cobra. *Ann Emerg Med* 1996; 28: 87–89.
66. Watt G, Theakston RDG, Hayes CG et al. Positive response to edrophonium in patients with neurotoxic envenoming by cobras (*Naja naja philippinensis*). *N Engl J Med* 1986; 315: 1444–1448.

Table 1. Examples of venomous snakes found in mountainous terrain

<i>Family</i>	<i>Subfamily</i>	<i>Locations</i>	<i>Examples</i>	
Viperidae	Viperinae (Old World vipers)	Europe	European viper (<i>Vipera aspis</i>) Common adder (<i>V berus</i>) Meadow viper (<i>V ursinii</i>)	
		Asia	Russell's viper (<i>Daboia russelii</i>) Saw-scaled viper (<i>Echis carinatus</i>)	
		Africa	Berg adder or Mountain adder (<i>Bitis atropos</i>)	
		Crotalinae (Pit vipers)	Americas	Timber rattlesnake (<i>Crotalus horridus</i>) Western rattlesnake (<i>C viridis</i>) Pacific rattlesnake (<i>C oreganus</i>) Ridge-nosed rattlesnake (<i>C willardi</i>) Rock rattlesnake (<i>C lepidus</i>) Dusky rattlesnake (<i>C triseriatus</i>) Neotropical rattlesnake (<i>C durissus</i>) Andean lancehead (<i>Bothrops andianus</i>) Andean forest pit viper (<i>Bothriopsis pulchra</i>) Inca forest pit viper (<i>B oligolepis</i>) Eyelash pit viper (<i>Bothriechis schlegelii</i>)
			Asia	Central Asian viper (<i>Vipera lebetina</i>) Mamushi (<i>Agkistrodon halys</i>) Himalayan pit viper (<i>Gloydius himalayanus</i>)
			Africa	Mossambic spitting cobra (<i>Naja mossambica</i>)
	Elapidae		Asia	Indian cobra (<i>Naja naja</i>) King cobra (<i>Ophiophagus hannah</i>) Common krait (<i>Bungus caeruleus</i>) Banded krait (<i>B fasciatus</i>)
			Americas	Brazilian giant coral snake (<i>Micrurus frontalis</i>) Red-tailed coral snake (<i>M mipartitus</i>)
			Australia	Tiger snake (<i>Notechis scutatus</i>)

Table 2. Some local and systemic symptoms and signs of venomous snakebite

Local

Puncture wounds or scratches (due to fangs and/or accessory teeth); may be difficult to see
Pain (may be early, burning, and severe or may be absent)
Redness (erythema)
Soft-tissue swelling (edema)
Bruising (ecchymosis)
Bloody oozing (sanguinous exudate) from fang marks
Blistering (vesicles and bullae filled with serum or blood)
Numbness or tingling at and around bite site
Red streaks along lymph vessels and swollen tender lymph glands (lymphangitis and lymphadenitis)
Tissue destruction (necrosis)

Systemic

Early collapse
Numbness or tingling remote from bite (eg, around lips)
Muscle twitching (fasciculations)
Weakness (paralysis) of muscles
Eyelid droop (ptosis)
Difficulty speaking (dysarthria)
Sweating and chills (diaphoresis)
Nausea, vomiting
Faintness or dizziness
Breathing quickly (tachypnea) or slowly (respiratory depression)
Blood pressure drop (hypotension)
Abdominal pain
Clotting disorders; clots and bleeding from any anatomic site
Headache
Stumbling (ataxia)
Fixed dilated pupils (cranial nerve palsy [not necessarily indicative of death])
Confusion
Loss of consciousness (syncope, coma)
Convulsions
Heart toxicity (acute myocardial infarction, hypotension, pulmonary edema, cardiac dysrhythmias)
Muscle toxicity with pain and tenderness (rhabdomyolysis, myoglobinuria, hyperkalemia, secondary cardiac dysrhythmias, and renal failure)



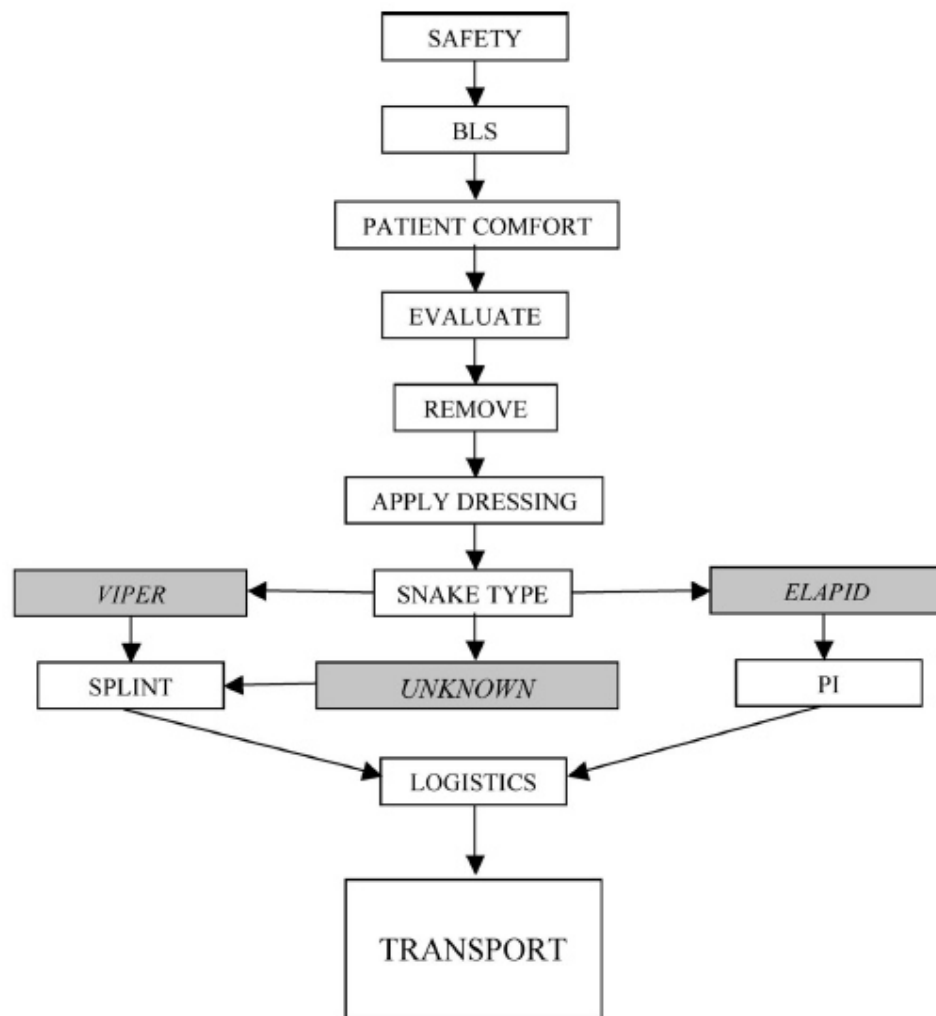

SAFETY - to victim & others.
- from snake & other hazards.

BLS = BASIC LIFE SUPPORT - check airway, breathing & circulation.
- open airway, rescue breathing, chest compressions as needed.

COMFORT - reassurance, warmth or cooling.
- rest, acetaminophen/paracetamol.
- clear fluids only.

EVALUATE - bite & secondary survey.
- mark edge, time & circumference.
- document all observations.

REMOVE - jewelry, tight clothing.
- no tourniquets.

DRESSING - dry gauze.

SNAKE TYPE - identify.
- only if safe.
- zoom photography.
- caution with "dead" snake.

SPLINT - apply to whole limb if possible.
- reduces pain, swelling and bleeding.

PI = PRESSURE IMMOBILIZATION - for non-necrotizing venomous snakebites only
- stretch bandage or clothing.
- wrap from lower end up limb, splint, secure with second wrap.
- tension same as for severe ankle sprain (approximately 40-70 mm Hg).

LOGISTICS - mobilize transport and help.
- contact Emergency Department or Poison Center

TRANSPORT - as soon as practical.

Figure 1. First-aid algorithm. Transportation is a priority and should be organized as soon as possible.



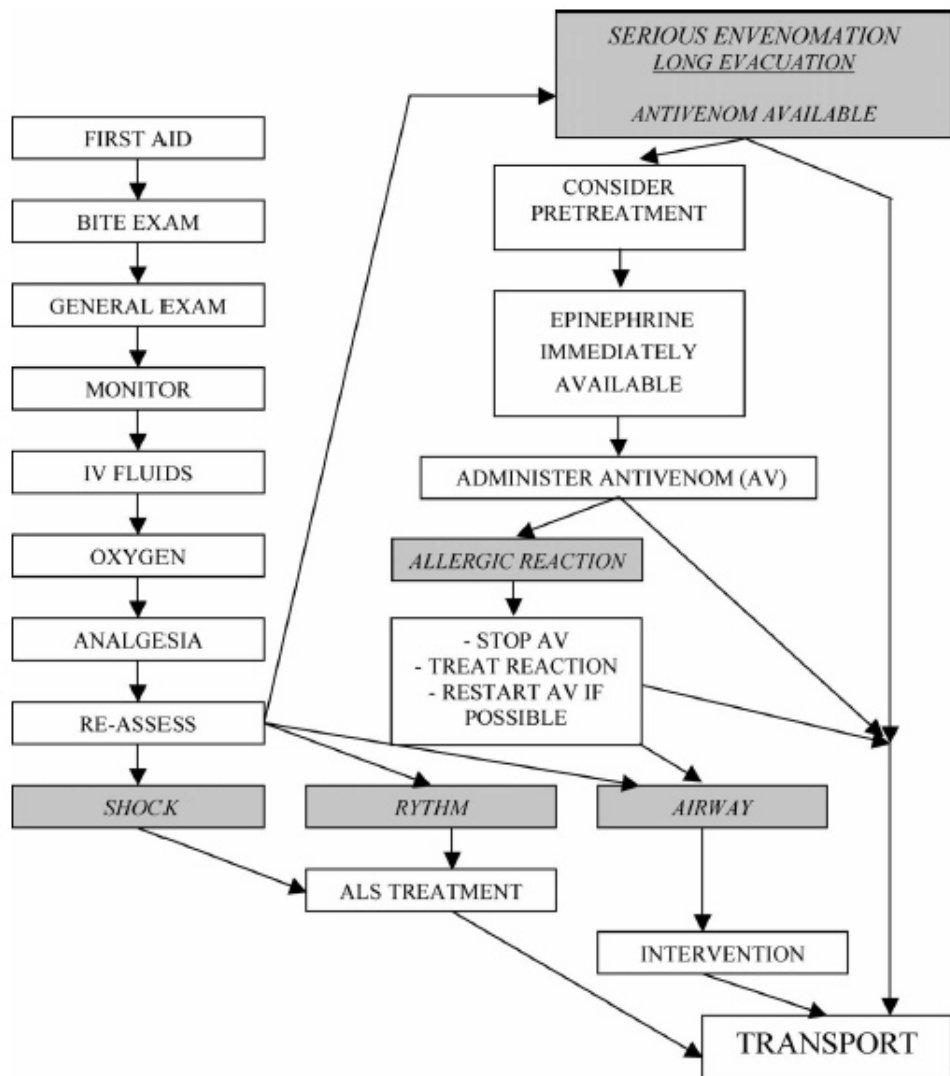

FIRST AID	- check steps done, ongoing.	ALS DRUGS = ADVANCED LIFE SUPPORT DRUGS	- treat dysrhythmias in usual fashion - epinephrine if suspect anaphylactoid reaction.
BITE EXAM	- bite, ooze, lymph nodes. - local progress, circumferences.	AIRWAY	- support ventilations. - atraumatic intubation if needed
GENERAL EXAM	- baseline cardiovascular, pulmonary and neurological systems. - signs of systemic envenomation.	PRETREAT	- consider antihistamines (H ₁ & H ₂ blockers) - consider epinephrine subcutaneously 0.25mg.
MONITOR	- vital signs - oximetry, cardiac monitor when available.	EPINEPHRINE	- appropriate intramuscular dose (0.01 mg/kg up to 0.5 mg) immediately available.
IV FLUIDS = INTRAVENOUS FLUIDS	- two wide-bore. - intraosseous if necessary. - crystalloid.	ANTIVENOM	- clinician, airway skills, equipment & drugs to treat anaphylactoid reaction. - refer to product insert for dose. - intravenous administration only
OXYGEN	- administer if available - monitor clinical signs and oximetry.	TREAT REACTION	- epinephrine, antihistamines, steroids. - airway intervention if needed

Figure 2. Advanced field medical treatment algorithm.

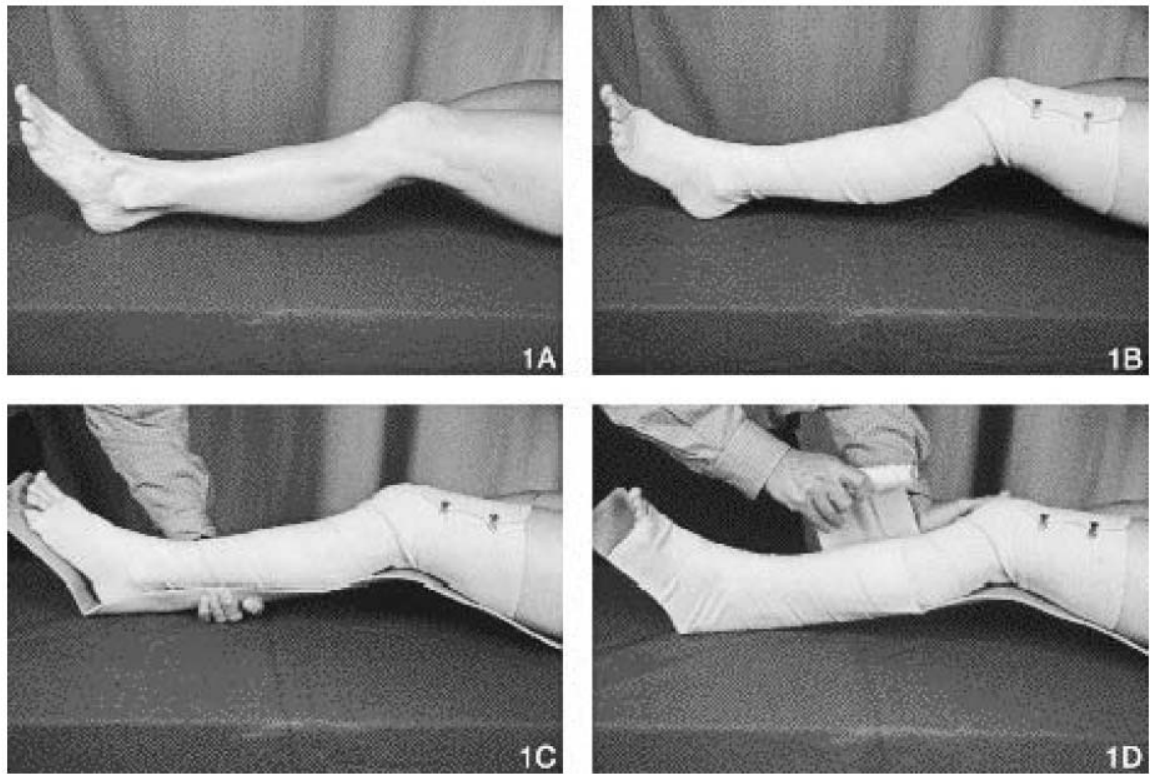

Figure 3. Pressure immobilization of the lower extremity using an elastic wrap and a SAM splint. **A,** Left lower extremity with simulated bite site to the top of the foot. **B,** The lower extremity is wrapped above the knee as high as possible with a compression bandage (W). **C,** A splint is placed behind the leg with the foot in a neutral position and the knee in a comfortable position. **D,** A second wrap is applied over the splint holding it firmly in place. (From Davidson.⁴⁸)